

REVIEW ARTICLE

CURRENT CONCEPTS

Memory Dysfunction

Andrew E. Budson, M.D., and Bruce H. Price, M.D.

From the Geriatric Research Education Clinical Center, Edith Nourse Rogers Memorial Veterans Hospital, Bedford, Mass., the Department of Neurology, Boston University, Boston, and the Department of Neurology, Division of Cognitive and Behavioral Neurology, Brigham and Women's Hospital, Boston (A.E.B.); and Harvard Medical School, Boston, and McLean Hospital, Belmont, Mass. (B.H.P.). Address reprint requests to Dr. Budson at GRECC, Bldg. 62, Rm. B30, Edith Nourse Rogers Memorial Veterans Hospital, 200 Springs Rd., Bedford, MA 01730, or at abudson@partners.org.

N Engl J Med 2005;352:692-9.

Copyright © 2005 Massachusetts Medical Society.

MEMORY FUNCTION IS VULNERABLE TO A VARIETY OF PATHOLOGIC processes including neurodegenerative diseases, strokes, tumors, head trauma, hypoxia, cardiac surgery, malnutrition, attention-deficit disorder, depression, anxiety, the side effects of medication, and normal aging.^{1,2} As such, memory impairment is commonly seen by physicians in multiple disciplines including neurology, psychiatry, medicine, and surgery. Memory loss is often the most disabling feature of many disorders, impairing the normal daily activities of the patients and profoundly affecting their families.

Some perceptions about memory, such as the concepts of “short-term” and “long-term,” have given way to a more refined understanding and improved classification systems. These changes result from neuropsychological studies of patients with focal brain lesions, neuroanatomical studies in humans and animals, experiments in animals, positron-emission tomography, functional magnetic resonance imaging, and event-related potentials.

Memory is now understood to be a collection of mental abilities that depend on several systems within the brain. In this article, we will discuss the following four memory systems that are of clinical relevance: episodic memory, semantic memory, procedural memory, and working memory (Table 1). We will summarize the current understanding of memory from the point of view of functional neuroimaging and studies of patients with brain insults, which should aid clinicians in the diagnosis and treatment of the memory disorders of their patients. As therapeutic interventions for memory disorders become available, clinicians will increasingly need to be aware of the various memory systems in the brain.

A memory system is a way for the brain to process information that will be available for use at a later time.³ Different memory systems depend on different neuroanatomical structures (Fig. 1 and 2). Some systems are associated with conscious awareness (explicit) and can be consciously recalled (declarative),⁴ whereas others are expressed by a change in behavior (implicit) and are typically unconscious (nondeclarative). Memory can also be categorized in many other ways, such as by the nature of the material to be remembered (e.g., verbal^{5,6} or visuospatial^{5,7}).

EPISODIC MEMORY

Episodic memory refers to the explicit and declarative memory system used to recall personal experiences framed in our own context, such as a short story or what you had for dinner last night. Episodic memory has largely been defined according to the inability of people with amnesia due to lesions of the medial temporal lobe to remember experiences that healthy people can remember. Thus, this memory system depends on the medial temporal lobes (including the hippocampus and the entorhinal and perirhinal cortices). Other critical structures in the episodic memory system (some of which are

Table 1. Selected Memory Systems.

| Memory System | Major Anatomical Structures Involved | Length of Storage of Memory | Type of Awareness | Examples |
|-------------------|--|---|--------------------------------------|--|
| Episodic memory | Medial temporal lobes, anterior thalamic nucleus, mammillary body, fornix, prefrontal cortex | Minutes to years | Explicit, declarative | Remembering a short story, what you had for dinner last night, and what you did on your last birthday |
| Semantic memory | Inferolateral temporal lobes | Minutes to years | Explicit, declarative | Knowing who was the first president of the United States, the color of a lion, and how a fork differs from a comb |
| Procedural memory | Basal ganglia, cerebellum, supplementary motor area | Minutes to years | Explicit or implicit, nondeclarative | Driving a car with a standard transmission (explicit) and learning the sequence of numbers on a touch-tone phone without trying (implicit) |
| Working memory | Phonologic: prefrontal cortex, Broca's area, Wernicke's area Spatial: prefrontal cortex, visual-association areas | Seconds to minutes; information actively rehearsed or manipulated | Explicit, declarative | Phonologic: keeping a phone number "in your head" before dialing Spatial: mentally following a route or rotating an object in your mind |

associated with a circuit described by Papez in 1937⁸) include the basal forebrain with the medial septum and diagonal band of Broca's area, the retrosplenial cortex, the presubiculum, the fornix, mammillary bodies, the mammillothalamic tract, and the anterior nucleus of the thalamus.² A lesion in any one of these structures may cause the impairment that is characteristic of dysfunction of the episodic memory system (Fig. 1).

Memory loss attributable to dysfunction of the episodic memory system follows a predictable pattern known as Ribot's law, which states that events just before an ictus are most vulnerable to dissolution, whereas remote memories are most resistant. Thus, in cases of dysfunction of the episodic memory system, the ability to learn new information is impaired (anterograde amnesia), recently learned information cannot be retrieved (retrograde amnesia), and remotely learned information is usually spared.⁹

Studies have shown that the episodic memory system includes the frontal lobes.^{5,10} Rather than being responsible for the retention of information, the frontal lobes are involved in the registration, acquisition, or encoding of information⁶; the retrieval of information without contextual and other cues¹¹; the recollection of the source of information¹²; and the assessment of the temporal sequence and recency of events.¹³ Studies have also shown that the left medial temporal and left frontal lobes are most active when a person is learning words,⁶ whereas

the right medial temporal and right frontal lobes are most active when learning visual scenes.⁷

One reason that the frontal lobes are important for encoding is that they permit the person to focus on the information to be remembered and to engage the medial temporal lobes. Dysfunction of the frontal lobes may cause distortions of episodic memory as well as false memories, such as information that is associated with the wrong context¹⁴ or with incorrect specific details.¹⁵ Extreme examples of memory distortions include confabulation, which occurs when "memories" are created to be consistent with current information,¹⁴ such as "remembering" that someone broke into the house and rearranged household items.

These differences between deficits in episodic memory that occur because of damage to the medial temporal lobes (and the Papez circuit) and those that occur because of damage to the frontal lobes can be conceptualized in an oversimplified but clinically useful analogy.¹⁶ The frontal lobes are analogous to the "file clerk" of the episodic memory system, the medial temporal lobes to the "recent memory file cabinet," and other cortical regions to the "remote memory file cabinet." Thus, if the frontal lobes are impaired, it is difficult — but not impossible — to get information in and out of storage. However, the information may be distorted owing to "improper filing" that leads to an inaccurate source, context, or sequence. If, however, the medial temporal lobes are rendered completely dysfunc-



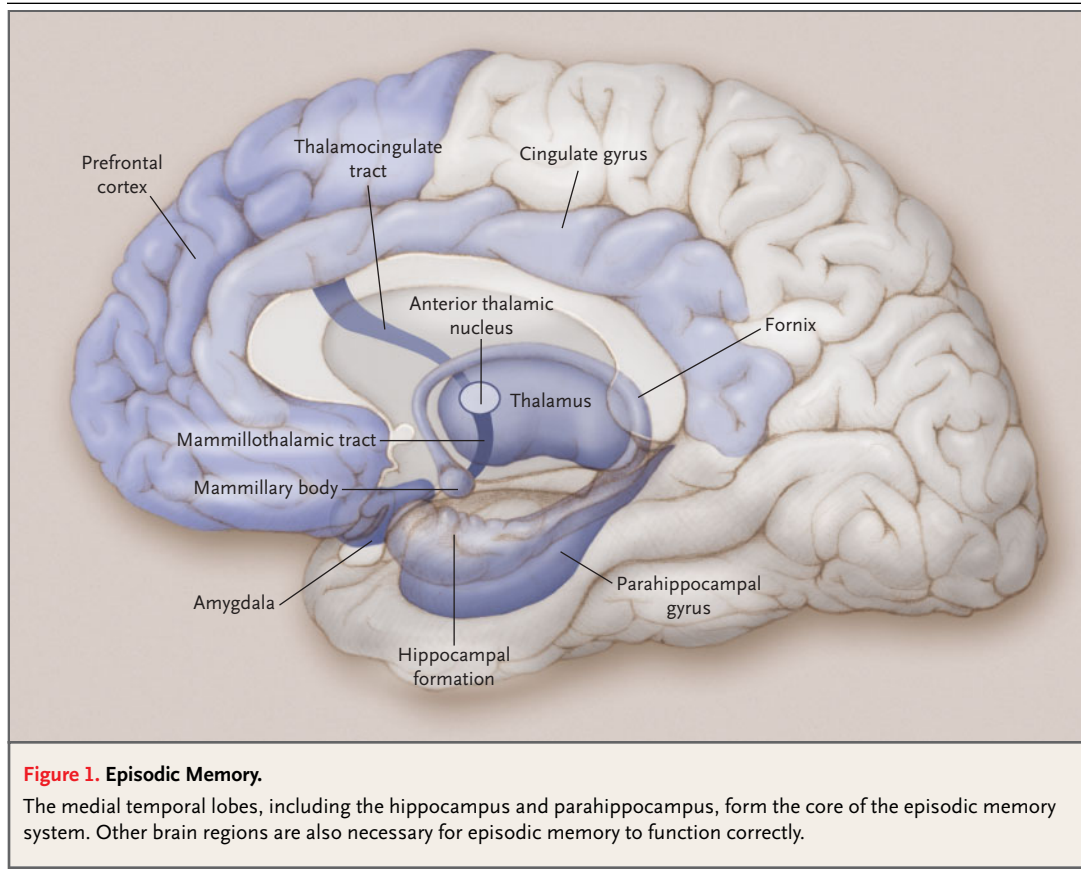

tional, it will be impossible for recent information to be retained. Older information that has been consolidated over a period of months or years is thought to be stored in other cortical regions and will therefore be available even when medial temporal lobes and the Papez circuit are damaged. For example, although patients with depression and those with Alzheimer's disease may exhibit episodic memory dysfunction, the former have a dysfunctional "file clerk" and the latter have a dysfunctional "recent memory file cabinet."

Disorders of episodic memory may be transient, such as those attributable to a concussion, a seizure, or transient global amnesia. Static disorders, such as traumatic brain injury, hypoxic or ischemic injury, single strokes, surgical lesions, and encephalitis, typically are maximal at onset (or for several days), improve (sometimes over periods of two years or more), and then are stable. Degenerative diseases, including Alzheimer's disease,¹⁷ dementia with Lewy bodies, and frontotemporal dementia, begin insidiously and progress gradually. Disorders affecting multiple brain regions, such as vascular de-

mentia and multiple sclerosis, progress in a stepwise manner. Other disorders of memory, such as those due to medications, hypoglycemia, tumors, and Korsakoff's syndrome, can have a more complicated and variable time course.

Once a disorder of episodic memory is suspected on the basis of a reported inability to remember recent information and experiences accurately, additional evaluation is warranted. A detailed history should be taken, with particular emphasis on the time course of the memory disorder. Interviewing a caregiver or other informant is usually critical for accuracy, since the patient will invariably not remember important aspects of the history. A history of other cognitive deficits (e.g., attention, language, visuospatial, and executive) should be elicited. A medical and neurologic examination should be performed, with a focus on searching for signs of systemic illness, focal neurologic injury, and neurodegenerative disorders.

Cursory cognitive testing may be performed by asking the patient to remember a short story or several words, or with the use of instruments such as

the Mini-Mental State Examination,¹⁸ the Blessed Dementia Scale,¹⁹ the Three Words–Three Shapes memory test,² the word-list memory test of the Consortium to Establish a Registry for Alzheimer's Disease,²⁰ the Drilled Word Span Test,² and the Seven-Minute Screen.²¹ In complex cases, a formal neuropsychological evaluation should be considered.

To aid in distinguishing disorders of episodic memory that are attributable to dysfunction of the frontal lobes from those attributable to dysfunction of the medial temporal lobes, difficulties in the encoding and retrieval of information should be contrasted with primary failure of storage. When information cannot be remembered even after encoding has been maximized by multiple rehearsals, and after retrieval demands have been minimized with the use of a multiple-choice recognition test, a primary failure of storage is present. (See the Supplementary Appendix, available with the full text of this article at www.nejm.org, for suggestions on how to use these tests in clinical practice.)

Laboratory and imaging studies will usually be indicated, according to the differential diagnosis. Treatment depends on the specific disorder. Cholinesterase inhibitors²² and memantine²³ have been approved by the Food and Drug Administration (FDA) to treat Alzheimer's disease; the former have also been used to treat vascular dementia²⁴ and dementia with Lewy bodies.²⁵ Two recent reviews discuss the effectiveness of these treatments.^{26,27}

SEMANTIC MEMORY

Semantic memory refers to our general store of conceptual and factual knowledge, such as the color of a lion or the first president of the United States, that is not related to any specific memory. Like episodic memory, semantic memory is a declarative and explicit memory system. Evidence that this memory system is different from episodic memory emerges from neuroimaging studies²⁸ and the fact that previously acquired semantic memory is spared in patients who have severe impairment of the episodic memory system, such as with disruption of the Papez circuit (e.g., in Korsakoff's syndrome) or surgical removal of the medial temporal lobes.²⁹

Since in its broadest sense semantic memory includes all our knowledge of the world not related to specific episodic memories, one could argue that it resides in multiple cortical areas. There is evidence, for example, that visual images are stored in

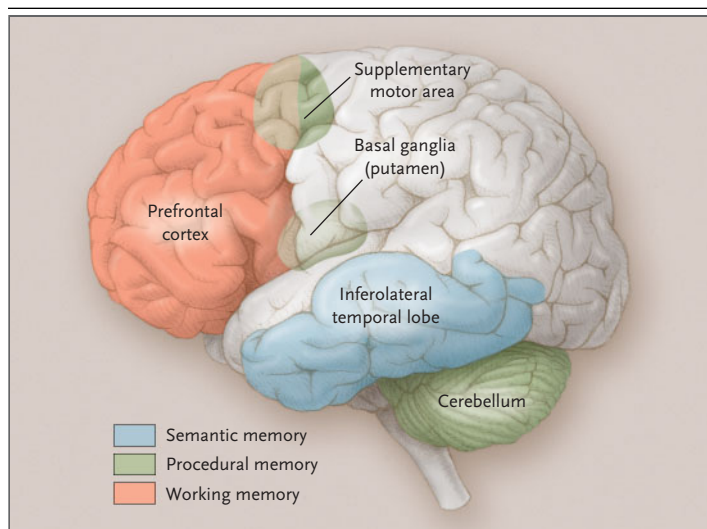

Figure 2. Semantic, Procedural, and Working Memories.

The inferolateral temporal lobes are important in the naming and categorization tasks by which semantic memory is typically assessed. However, in the broadest sense, semantic memory may reside in multiple and diverse cortical areas that are related to various types of knowledge. The basal ganglia, cerebellum, and supplementary motor area are critical for procedural memory. The prefrontal cortex is active in virtually all working memory tasks. Other cortical and subcortical brain regions will also be active, depending on the type and complexity of the working memory task.

nearby visual-association areas.³⁰ However, a more restrictive view of semantic memory, one that is justified in light of the naming and categorization tasks by which it is usually measured, localizes semantic memory to the inferolateral temporal lobes (Fig. 2).^{31,32}

Alzheimer's disease is the most common clinical disorder disrupting semantic memory. This disruption may be attributable to pathology in the inferolateral temporal lobes³³ or to pathology in frontal cortices,³⁴ leading to poor activation and retrieval of semantic information.³⁵ In Alzheimer's disease, episodic and semantic memory decline independently of each other, supporting the idea that two separate memory systems are impaired in this disorder.³⁶

Other causes of the impairment of semantic memory include almost any disorder that may disrupt the inferolateral temporal lobes, such as traumatic brain injury, stroke, surgical lesions, encephalitis, and tumors (Table 2). Patients with the temporal variant of frontotemporal dementia, known as semantic dementia, also exhibit deficits in all functions of semantic memory, including

Table 2. Four Memory Systems and Common Clinical Disorders That Disrupt Them.*

| |
|---|
| Episodic memory |
| Alzheimer's disease |
| Mild cognitive impairment, amnesic type |
| Dementia with Lewy bodies |
| Encephalitis (most commonly, herpes simplex encephalitis) |
| Frontal variant of frontotemporal dementia |
| Korsakoff's syndrome |
| Transient global amnesia |
| Concussion |
| Traumatic brain injury |
| Seizure |
| Hypoxic-ischemic injury |
| Cardiopulmonary bypass |
| Side effects of medication |
| Deficiency of vitamin B ₁₂ |
| Hypoglycemia |
| Anxiety |
| Temporal-lobe surgery |
| Vascular dementia |
| Multiple sclerosis |
| Semantic memory |
| Alzheimer's disease |
| Semantic dementia (temporal variant of frontotemporal dementia) |
| Traumatic brain injury |
| Encephalitis (most commonly, herpes simplex encephalitis) |
| Procedural memory |
| Parkinson's disease |
| Huntington's disease |
| Progressive supranuclear palsy |
| Olivopontocerebellar degeneration |
| Depression |
| Obsessive-compulsive disorder |
| Working memory |
| Normal aging |
| Vascular dementia |
| Frontal variant of frontotemporal dementia |
| Alzheimer's disease |
| Dementia with Lewy bodies |
| Multiple sclerosis |
| Traumatic brain injury |
| Side effects of medication |
| Attention deficit-hyperactivity disorder |
| Obsessive-compulsive disorder |
| Schizophrenia |
| Parkinson's disease |
| Huntington's disease |
| Progressive supranuclear palsy |
| Cardiopulmonary bypass |
| Deficiency of vitamin B ₁₂ |

* Tumors, strokes, hemorrhages, and other focal disease processes may affect these memory systems, depending on the neuroanatomical structures disrupted.

naming and single-word comprehension and impoverished general knowledge. They show relative preservation of other components of speech, perceptual and nonverbal problem-solving skills, and episodic memory.³⁷

Disorders of semantic memory should be suspected when patients have difficulty naming items whose names they previously knew. The evaluation for disorders of semantic memory should include the same components as the evaluation used for disorders of episodic memory. The history and cognitive examination should ascertain whether the problem is solely attributable to a difficulty in recalling people's names and other proper nouns, which is common, particularly in healthy older adults, or to a true loss of semantic information. Patients with mild dysfunction of semantic memory may show only reduced generation of words for semantic categories (e.g., the number of names of animals that can be generated in one minute), whereas patients with a more severe impairment of semantic memory typically show a two-way naming deficit (i.e., they are unable to name an item when it is described and are also unable to describe an item when they are given its name). These more severely affected patients also show impoverished general knowledge. Treatment depends on the specific disorder.

PROCEDURAL MEMORY

Procedural memory refers to the ability to learn behavioral and cognitive skills and algorithms that are used at an automatic, unconscious level. Procedural memory is nondeclarative but during acquisition may be either explicit (such as learning to drive a car with a standard transmission) or implicit (such as learning the sequence of numbers on a touch-tone phone without conscious effort). That procedural memory can be spared in patients who have severe deficits of the episodic-memory system, such as patients with Korsakoff's syndrome or Alzheimer's disease or who have undergone surgical removal of the medial temporal lobes,^{29,38} demonstrates that procedural memory depends on a memory system that is separate and distinct from the episodic memory and semantic memory systems.

Research with the use of functional imaging has shown that brain regions involved in procedural memory, including the supplementary motor area, basal ganglia, and cerebellum, become active as a new task is being learned (Fig. 2).³⁹ Corroborating evidence comes from studies of patients with le-

sions in the basal ganglia or cerebellum who show impairment in learning procedural skills.⁴⁰ Because the disease process in early Alzheimer's disease affects cortical and limbic structures while sparing the basal ganglia and cerebellum, these patients show deficits in episodic memory but normal acquisition and maintenance of procedural skills.

Parkinson's disease is the most common disorder affecting procedural memory. Other neurodegenerative diseases that disrupt procedural memory include Huntington's disease and olivopontocerebellar degeneration. Patients in the early stages of these disorders perform nearly normally on episodic memory tests but show an impaired ability to learn skills.^{38,41} Tumors, strokes, hemorrhages, and other causes of damage to the basal ganglia or cerebellum may also disrupt procedural memory. Patients with major depression have also been shown to have impairment in procedural memory, perhaps because depression may involve dysfunction of the basal ganglia (Table 2).⁴²

Disruption of procedural memory should be suspected when patients show evidence of either the loss of previously learned skills or substantial impairment in learning new skills. For example, patients may lose the ability to perform automatic, skilled movements, such as writing, playing a musical instrument, or swinging a golf club. Although they may be able to relearn the fundamentals of these skills, explicit thinking is often required for their performance. As a result, patients with damage to the procedural memory system may never achieve the automatic effortlessness of simple motor tasks that healthy people take for granted.

Evaluation of disorders of procedural memory is similar to that of disorders of episodic memory; treatment of the underlying cause depends on the specific disease process. It is worth noting that patients whose episodic memory has been devastated by encephalitis, for example, have had success in rehabilitation by using the procedural memory system to learn new skills.⁴³

WORKING MEMORY

Working memory is a combination of the traditional fields of attention, concentration, and short-term memory. It refers to the ability to temporarily maintain and manipulate information that one needs to keep in mind. Because it requires active and conscious participation, working memory is an explicit and declarative memory system. Working memory

has traditionally been divided into components that process phonologic information (e.g., keeping a phone number "in your head") or spatial information (e.g., mentally following a route) and an executive system that allocates attentional resources.⁴⁴

Numerous studies have shown that working memory uses a network of cortical and subcortical areas, depending on the particular task.⁴⁵ However, virtually all tasks involving working memory require participation of the prefrontal cortex (Fig. 2).⁵ Typically, the network of cortical and subcortical areas includes posterior brain regions (e.g., visual-association areas) that are linked with prefrontal regions to form a circuit. Studies have shown that phonologic working memory tends to involve more regions on the left side of the brain, whereas spatial working memory tends to involve more regions on the right side.⁵ Studies have also shown that more difficult tasks involving working memory require bilateral brain activation, regardless of the nature of the material being manipulated.⁴⁶ Furthermore, there is an increase in the number of activated brain regions in the prefrontal cortex as the complexity of the task increases.⁴⁷

Because working memory depends on a network of activity that includes subcortical structures as well as frontal and parietal cortical regions, many neurodegenerative diseases impair working-memory tasks. Studies have shown that patients with Alzheimer's, Parkinson's, or Huntington's disease or dementia with Lewy bodies, as well as less common disorders such as progressive supranuclear palsy, may show impaired working memory (Table 2).^{48,49} In addition to neurodegenerative diseases, almost any disease process that disrupts the frontal lobes or their connections to posterior cortical regions and subcortical structures can interfere with working memory. Such processes include strokes, tumors, head injury, and multiple sclerosis, among others.^{50,51} Because phonologic working memory involves the silent rehearsal of verbal information, almost any kind of aphasia can also impair it. Although the pathophysiology is not well understood, disorders that diminish attentional resources, such as attention deficit-hyperactivity disorder, obsessive-compulsive disorder, schizophrenia, and depression, can also impair working memory.⁵²⁻⁵⁴

A disorder of working memory can present in several ways. Most commonly, the patient will show an inability to concentrate or pay attention. Difficulty performing a new task involving multistep instructions may be seen. A disorder of working mem-

ory may also present as a problem with episodic memory. In such cases, the evaluation will show a primary failure of encoding, because in order to transfer information into episodic memory, the information must first be “kept in mind” by working memory.⁵

Evaluation of working memory is similar to that of disorders of episodic memory. Treatment depends on the specific cause; for instance, stimulants have been approved by the FDA to treat attention deficit-hyperactivity disorder.^{55,56}

CONCLUSION

Traditionally, memory has been viewed as a simple concept. In fact, the use of various methods has pro-

duced converging and complementary lines of evidence, suggesting that memory is composed of separate and distinct systems. A single disease process (such as Alzheimer’s disease) may impair more than one memory system. Improved understanding of the types of memory will aid clinicians in the diagnosis and treatment of their patients’ memory disorders. This knowledge will become increasingly important as more specific strategies emerge for the treatment of memory dysfunction.

Dr. Budson reports having received consultation or lecture fees from Eisai, Forest Pharmaceuticals, Janssen, and Pfizer.

We are indebted to Daniel Schacter, David Wolk, Daniel Press, Jeffrey Joseph, Dorene Rentz, Paul Solomon, and Hyemi Chong for their helpful comments on the manuscript, figures, and supplementary appendix.

REFERENCES

- Newman MF, Kirschner JL, Phillips-Bute B, et al. Longitudinal assessment of neurocognitive function after coronary-artery bypass surgery. *N Engl J Med* 2001; 344:395-402. [Erratum, *N Engl J Med* 2001;344:1876.]
- Mesulam M-M. Principles of behavioral and cognitive neurology. 2nd ed. New York: Oxford University Press, 2000.
- Schacter DL, Tulving E. Memory systems 1994. Cambridge, Mass.: MIT Press, 1994.
- Squire LR. Memory and the hippocampus: a synthesis from findings with rats, monkeys, and humans. *Psychol Rev* 1992; 99:195-231. [Erratum, *Psychol Rev* 1992; 99:582.]
- Fletcher PC, Henson RNA. Frontal lobes and human memory: insights from functional neuroimaging. *Brain* 2001;124:849-81.
- Wagner AD, Schacter DL, Rotte M, et al. Building memories: remembering and forgetting of verbal experiences as predicted by brain activity. *Science* 1998;281:1188-91.
- Brewer JB, Zhao Z, Desmond JE, Glover GH, Gabrieli JD. Making memories: brain activity that predicts how well visual experience will be remembered. *Science* 1998; 281:1185-7.
- Papez JW. A proposed mechanism of emotion. *Arch Neurol Psychiatry* 1937;38: 725-43.
- Ribot T. Diseases of memory: an essay in the positive psychology. Smith WH, trans. Vol. 41 of The international scientific series. New York: Appleton, 1882.
- Simons JS, Spiers HJ. Prefrontal and medial temporal lobe interactions in long-term memory. *Nat Rev Neurosci* 2003;4: 637-48.
- Petrides M. The mid-ventrolateral prefrontal cortex and active mnemonic retrieval. *Neurobiol Learn Mem* 2002;78:528-38.
- Johnson MK, Kounios J, Nolde SE. Electrophysiological brain activity and memory source monitoring. *Neuroreport* 1997;8: 1317-20.
- Kopelman MD, Stanhope N, Kingsley D. Temporal and spatial context memory in patients with focal frontal, temporal lobe, and diencephalic lesions. *Neuropsychologia* 1997;35:1533-45. [Erratum, *Neuropsychologia* 1998;36:796.]
- Johnson MK, O’Connor M, Cantor J. Confabulation, memory deficits, and frontal dysfunction. *Brain Cogn* 1997;34:189-206.
- Budson AE, Sullivan AL, Mayer E, Daffner KR, Black PM, Schacter DL. Suppression of false recognition in Alzheimer’s disease and in patients with frontal lobe lesions. *Brain* 2002;125:2750-65.
- Budson AE, Price BH. Memory: clinical disorders. In: Encyclopedia of life sciences. Vol. 11. London: Nature Publishing Group, 2002:529-36.
- Solomon PR, Budson AE. Alzheimer’s disease. *Clin Symp* 2003;54:1-40.
- Folstein MF, Folstein SE, McHugh PR. “Mini-mental state”: a practical method for grading the cognitive state of patients for the clinician. *J Psychiatr Res* 1975;12:189-98.
- Blessed G, Tomlinson BE, Roth M. The association between quantitative measures of dementia and of senile change in the cerebral grey matter of elderly subjects. *Br J Psychiatry* 1968;114:797-811.
- Welsh KA, Butters N, Mohs RC, et al. The Consortium to Establish a Registry for Alzheimer’s Disease (CERAD). V. A normative study of the neuropsychological battery. *Neurology* 1994;44:609-14.
- Solomon PR, Hirschhoff A, Kelly B, et al. A 7 minute neurocognitive screening battery highly sensitive to Alzheimer’s disease. *Arch Neurol* 1998;55:349-55.
- Winblad B, Engedal K, Soininen H, et al. A 1-year, randomized, placebo-controlled study of donepezil in patients with mild to moderate AD. *Neurology* 2001;57:489-95.
- Tariot PN, Farlow MR, Grossberg GT, Graham SM, McDonald S, Gergel I. Memantine treatment in patients with moderate to severe Alzheimer disease already receiving donepezil: a randomized controlled trial. *JAMA* 2004;291:317-24.
- Moretti R, Torre P, Antonello RM, Cazzato G, Bava A. Use of galantamine to treat vascular dementia. *Lancet* 2002;360:1512-3.
- McKeith I, Del Ser T, Spano P, et al. Efficacy of rivastigmine in dementia with Lewy bodies: a randomised, double-blind, placebo-controlled international study. *Lancet* 2000;356:2031-6.
- Cummings JL. Alzheimer’s disease. *N Engl J Med* 2004;351:56-67.
- Press DZ. Parkinson’s disease dementia — a first step? *N Engl J Med* 2004;351: 2547-9.
- Schacter DL, Wagner AD, Buckner RL. Memory systems of 1999. In: Tulving E, Craik FIM, eds. The Oxford handbook of memory. New York: Oxford University Press, 2000:627-43.
- Corkin S. Lasting consequences of bilateral medial temporal lobectomy: clinical course and experimental findings in H.M. *Semin Neurol* 1984;4:249-59.
- Vaidya CJ, Zhao M, Desmond JE, Gabrieli JD. Evidence for cortical encoding specificity in episodic memory: memory-induced re-activation of picture processing areas. *Neuropsychologia* 2002;40:2136-43.
- Damasio H, Grabowski TJ, Tranel D, Hichwa RD, Damasio AR. A neural basis for lexical retrieval. *Nature* 1996;380:499-505. [Erratum, *Nature* 1996;381:810.]
- Perani D, Cappa SF, Schnur T, et al. The neural correlates of verb and noun processing: a PET study. *Brain* 1999;122:2337-44.
- Price JL, Morris JC. Tangles and plaques in nondemented aging and “preclinical” Alzheimer’s disease. *Ann Neurol* 1999;45: 358-68.

34. Lidstrom AM, Bogdanovic N, Hesse C, Volkman I, Davidsson P, Blennow K. Clusterin (apolipoprotein J) protein levels are increased in hippocampus and in frontal cortex in Alzheimer's disease. *Exp Neurol* 1998;154:511-21.
35. Balota DA, Watson JM, Duchek JM, Ferraro FR. Cross-modal semantic and homographic priming in healthy young, healthy old, and in Alzheimer's disease individuals. *J Int Neuropsychol Soc* 1999;5:626-40.
36. Green JD, Hodges JR. Identification of famous faces and famous names in early Alzheimer's disease: relationship to anterograde episodic and general semantic memory. *Brain* 1996;119:111-28.
37. Hodges JR. Frontotemporal dementia (Pick's disease): clinical features and assessment. *Neurology* 2001;56:S6-S10.
38. Heindel WC, Salmon DP, Shults CW, Walicke PA, Butters N. Neuropsychological evidence for multiple implicit memory systems: a comparison of Alzheimer's, Huntington's, and Parkinson's disease patients. *J Neurosci* 1989;9:582-7.
39. Daselaar SM, Rombouts SA, Veltman DJ, Raaijmakers JG, Jonker C. Similar network activated by young and old adults during the acquisition of a motor sequence. *Neurobiol Aging* 2003;24:1013-9.
40. Exner C, Koschack J, Irle E. The differential role of premotor frontal cortex and basal ganglia in motor sequence learning: evidence from focal basal ganglia lesions. *Learn Mem* 2002;9:376-86.
41. Salmon DP, Lineweaver TT, Heindel WC. Nondeclarative memory in neurodegenerative disease. In: Troster AI, ed. Memory in neurodegenerative disease: biological, cognitive, and clinical perspectives. Cambridge, England: Cambridge University Press, 1998:210-25.
42. Sabe L, Jason L, Juejati M, Leiguarda R, Starkstein SE. Dissociation between declarative and procedural learning in dementia and depression. *J Clin Exp Neuropsychol* 1995;17:841-8.
43. Glisky EL, Schacter DL. Extending the limits of complex learning in organic amnesia: computer training in a vocational domain. *Neuropsychologia* 1989;27:107-20.
44. Baddeley AD. Recent developments in working memory. *Curr Opin Neurobiol* 1998;8:234-8.
45. Rowe JB, Toni I, Josephs O, Frackowiak RS, Passingham RE. The prefrontal cortex: response selection or maintenance within working memory? *Science* 2000;288:1656-60.
46. Newman SD, Carpenter PA, Varma S, Just MA. Frontal and parietal participation in problem solving in the Tower of London: fMRI and computational modeling of planning and high-level perception. *Neuropsychologia* 2003;41:1668-82.
47. Jaeggi SM, Seewer R, Nirkko AC, et al. Does excessive memory load attenuate activation in the prefrontal cortex? Load-dependent processing in single and dual tasks: functional magnetic resonance imaging study. *Neuroimage* 2003;19:210-25.
48. Calderon J, Perry RJ, Erzinclioglu SW, Berrios GE, Dening TR, Hodges JR. Perception, attention, and working memory are disproportionately impaired in dementia with Lewy bodies compared with Alzheimer's disease. *J Neurol Neurosurg Psychiatry* 2001;70:157-64.
49. Gotham AM, Brown RG, Marsden CD. 'Frontal' cognitive functions in patients with Parkinson's disease 'on' and 'off' levodopa. *Brain* 1988;111:299-321.
50. Kubat-Silman AK, Dagenbach D, Absher JR. Patterns of impaired verbal, spatial, and object working memory after thalamic lesions. *Brain Cogn* 2002;50:178-93.
51. Sfagos C, Papageorgiou CC, Kosma KK, et al. Working memory deficits in multiple sclerosis: a controlled study with auditory P600 correlates. *J Neurol Neurosurg Psychiatry* 2003;74:1231-5.
52. Egeland J, Sundet K, Rund BR, et al. Sensitivity and specificity of memory dysfunction in schizophrenia: a comparison with major depression. *J Clin Exp Neuropsychol* 2003;25:79-93.
53. Klingberg T, Forssberg H, Westerberg H. Training of working memory in children with ADHD. *J Clin Exp Neuropsychol* 2002;24:781-91.
54. Purcell R, Maruff P, Kyrios M, Pantelis C. Cognitive deficits in obsessive-compulsive disorder on tests of frontal-striatal function. *Biol Psychiatry* 1998;43:348-57.
55. Elia J, Ambrosini PJ, Rapoport JL. Treatment of attention-deficit-hyperactivity disorder. *N Engl J Med* 1999;340:780-8.
56. Mehta MA, Goodyer IM, Sahakian BJ. Methylphenidate improves working memory and set-shifting in AD/HD: relationships to baseline memory capacity. *J Child Psychol Psychiatry* 2004;45:293-305.

Copyright © 2005 Massachusetts Medical Society.

POSTING PRESENTATIONS AT MEDICAL MEETINGS ON THE INTERNET

Posting an audio recording of an oral presentation at a medical meeting on the Internet, with selected slides from the presentation, will not be considered prior publication. This will allow students and physicians who are unable to attend the meeting to hear the presentation and view the slides. If there are any questions about this policy, authors should feel free to call the *Journal's* Editorial Offices.